

症例

70代 女性

【検体】 甲状腺穿刺吸引

【臨床診断】 腺腫様甲状腺腫・濾胞性腫瘍疑い

【臨床経過】 内科受診時のCTで甲状腺結節指摘

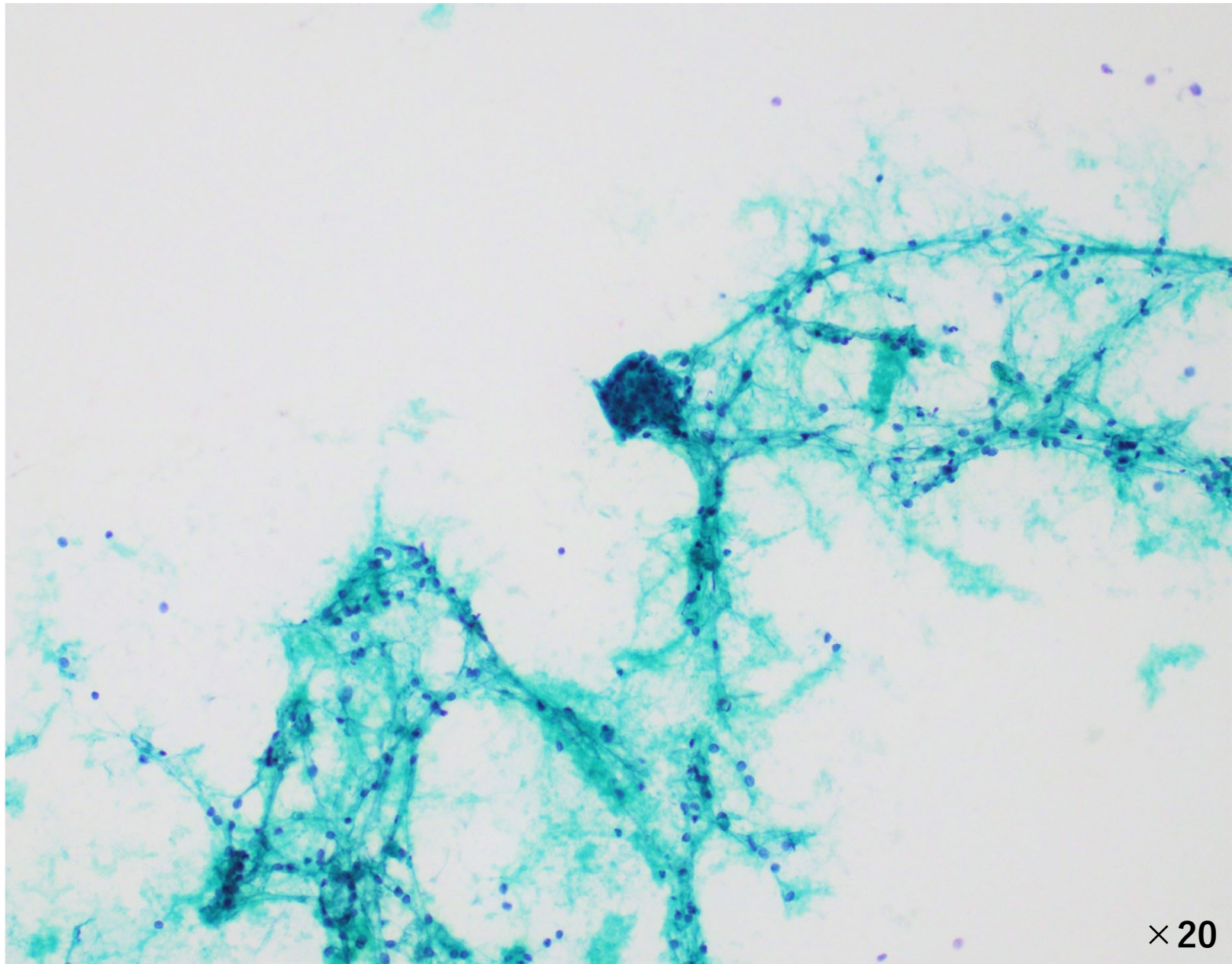

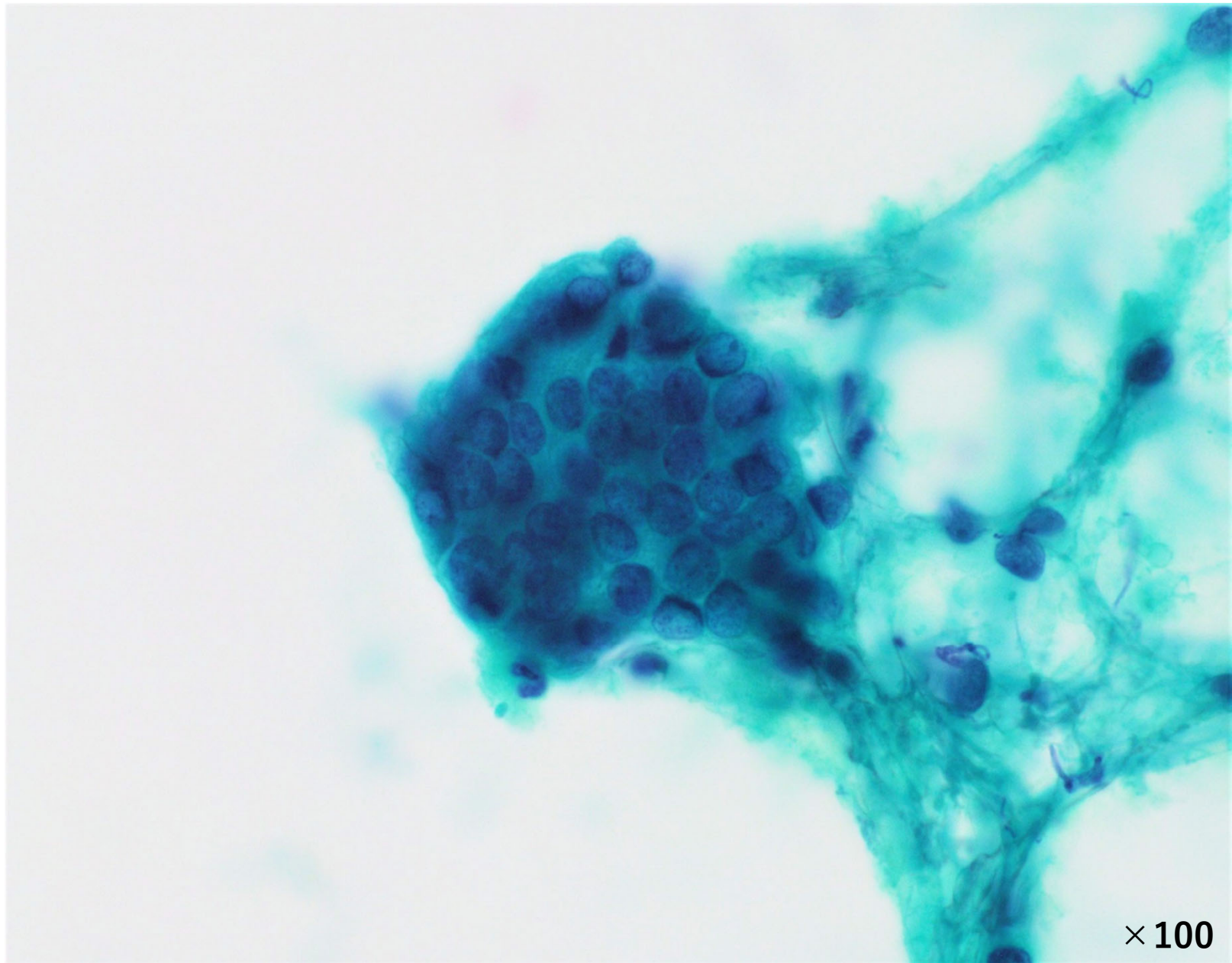

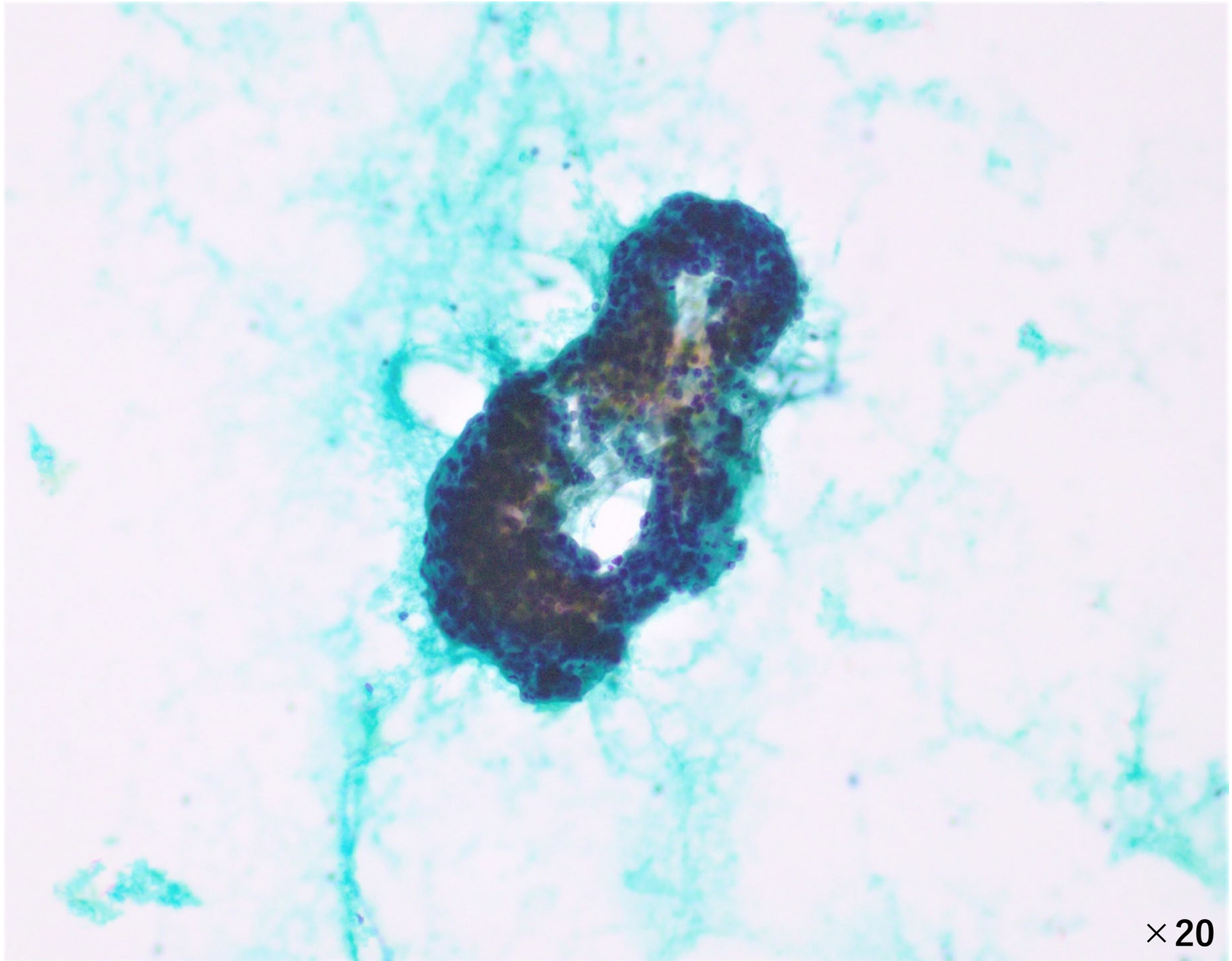

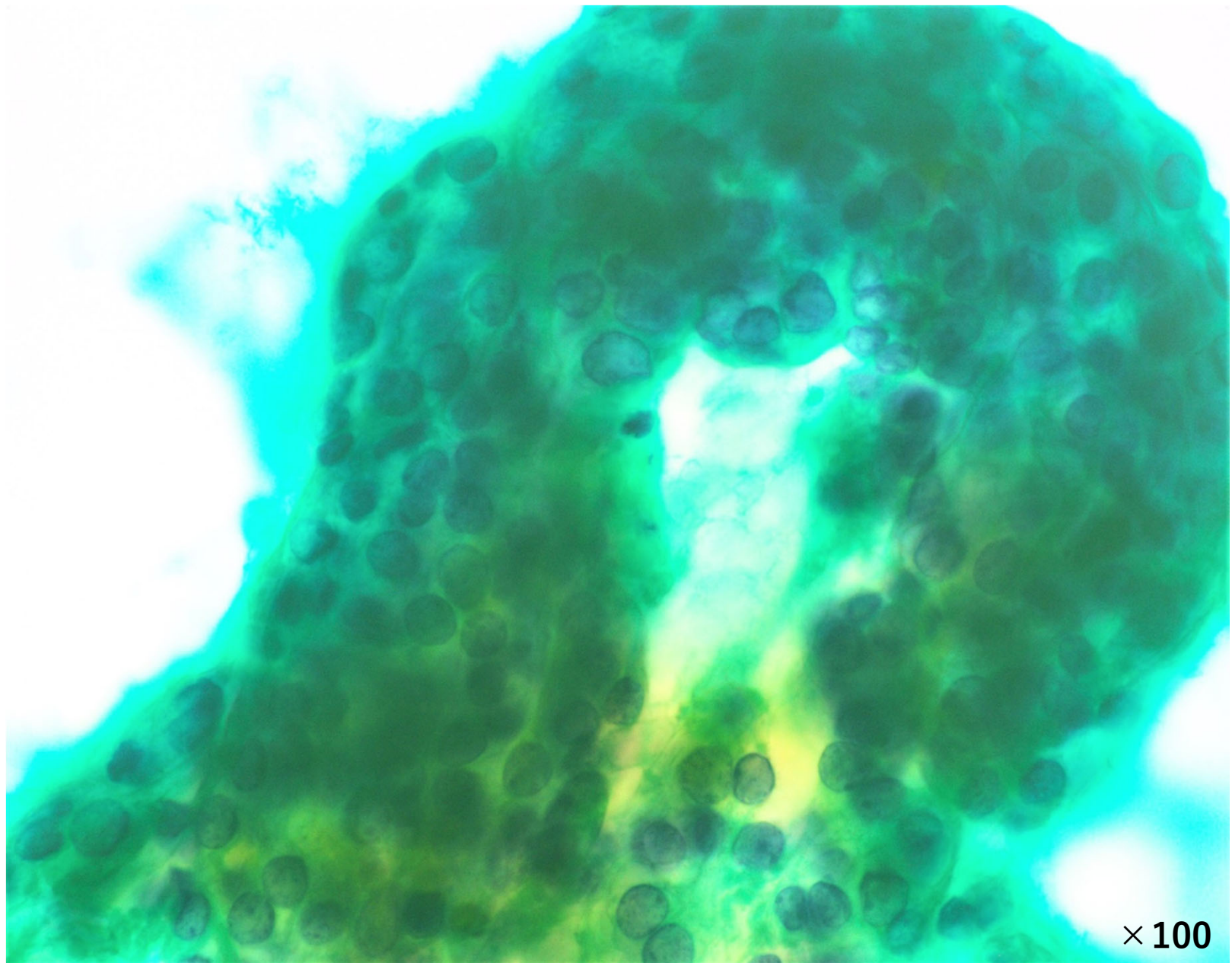

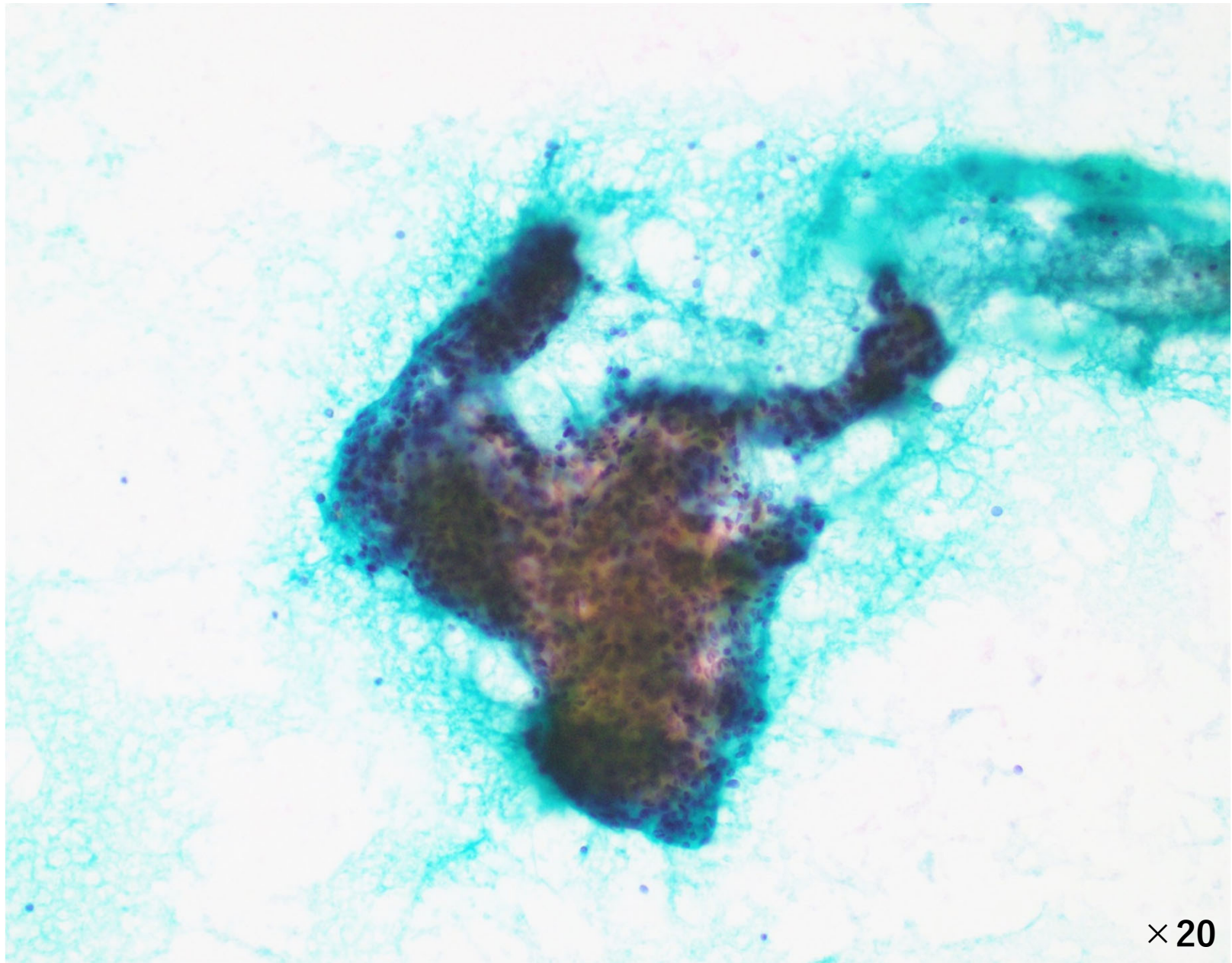

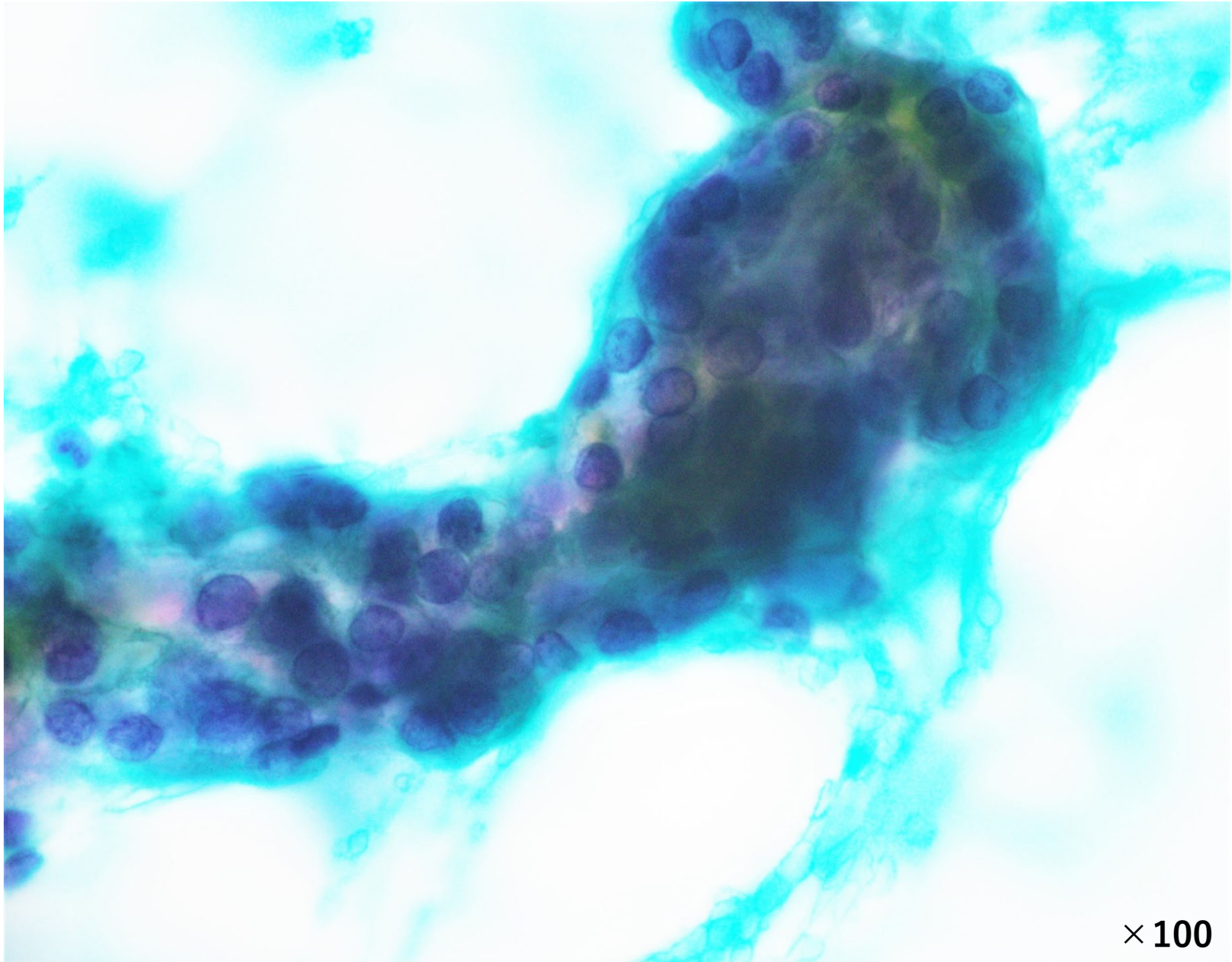

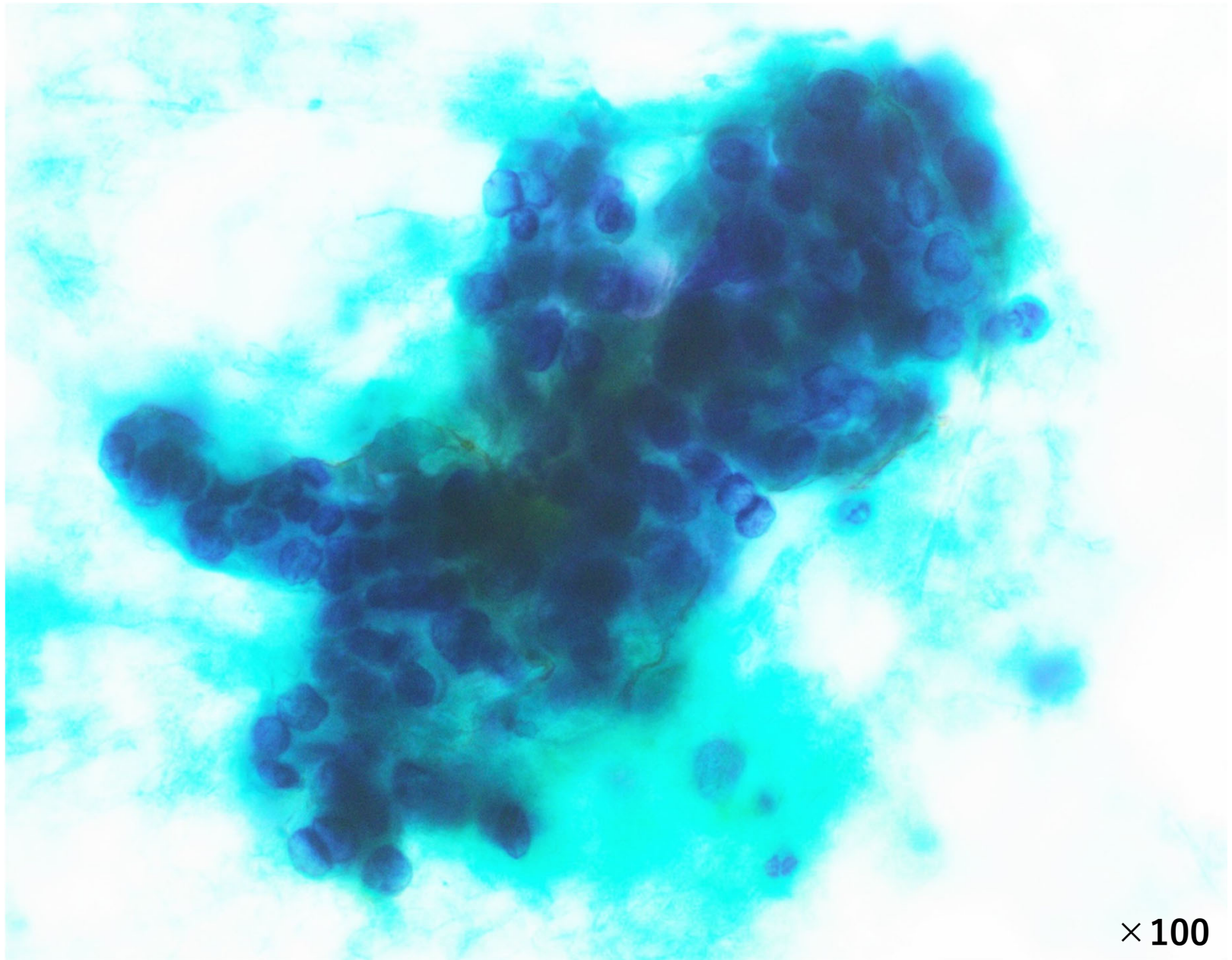

× 100